

## Case Report

J Clin Otolaryngol Head Neck Surg 2023;34(4):225-230 https://doi.org/10.35420/jcohns.2023.34.4.225

Journal of Clinical Otolaryngology Head and Neck Surgery

eISSN: 2713-833X pISSN: 1225-0244

# A Case of Secretory Carcinoma in Sinonasal Cavity

Dongha Kim<sup>1</sup>, Wookjin Oh<sup>2</sup>, Aeree Kim<sup>2</sup>, Jae-Min Shin<sup>3</sup>

#### **ABSTRACT**

Secretory carcinoma, a low-grade salivary gland tumor discovered in 2010, predominantly occurs in major salivary glands and the oral cavity. Incidences of secretory carcinoma in the sinonasal cavity are exceedingly rare. This study reports a case of secretory carcinoma within the left nasal cavity of a 62-year-old male patient, diagnosed following endoscopic excision. Subsequently, the patient underwent endoscopic medial maxillectomy and postoperative radiotherapy, displaying no signs of recurrence after a 24-month follow-up period. By sharing our experience with this uncommon disease, our objective is to advance comprehension of secretory carcinoma concerning its diagnosis, treatment, and prognosis.

**KEY WORDS:** Mammary analogue secretory carcinoma; Pathology; Biomarkers; Tumor; Immunohistochemistry.

## Introduction

Mammary analogue secretory carcinoma, a recently described carcinoma of the salivary gland, was previously categorized as acinar cell carcinoma of the salivary gland or low-grade cystadenocarcinoma not otherwise specified. In 2010, Skalova et al. identified 16 samples of salivary gland carcinoma exhibiting morphologic and immunohistochemical features akin to secretory carcinoma of the breast. All but one of these samples demonstrated a recurrent balanced chromosomal translocation, t(12;15) (p13;q25) ETV6-NTRK3, a hallmark of secretory carcinoma of the breast. In 2017, the World Health Organization (WHO) revised the nomenclature to Secretory Carcinoma (SC).

SCs typically occur in the salivary gland, and SC within the sinonasal cavity is exceptionally rare. In this report, we present a case of SC in the sinonasal cavity.

# Case Report

A 62-year-old male presented to the outpatient otolaryngology-head and neck surgery clinic with recurrent epistaxis from the right side. The patient had received bilateral upper molar implants and had no documented history of alcohol consumption or smoking. Endoscopic evaluation revealed a pale fragile tumorous lesion that nearly occluded the left nasal cavity and a nasal polyp in the right nasal cavity (Fig. 1). Computed tomography (CT) scans revealed a well-defined,

Received: October 19, 2023 / Revised: November 13, 2023 / Accepted: November 15, 2023

Corresponding author: Jae-Min Shin, Department of Otorhinolaryngology-Head and Neck Surgery, Korea University Anam Hospital, Korea University College of Medicine, Seoul 02841, Korea

Tel: +82-2-920-3816, Fax: +82-2-925-5233, E-mail: shinjm0601@korea.ac.kr

Copyright © 2023. The Busan, Ulsan, Gyeoungnam Branch of Korean Society of Otolaryngology-Head and Neck Surgery.

This is an Open Access article distributed under the terms of the Creative Commons Attribution Non-Commercial License (http://creativecommons.org/licenses/by-nc/4.0/) which permits unrestricted non-commercial use, distribution, and reproduction in any medium, provided the original work is properly cited.

http://www.jcohns.org

<sup>&</sup>lt;sup>1</sup>Department of Otorhinolaryngology-Head and Neck Surgery, Korea University Guro Hospital, Korea University College of Medicine, Seoul, Korea

<sup>&</sup>lt;sup>2</sup>Department of Pathology, Korea University Guro Hospital, Korea University College of Medicine, Seoul, Korea

<sup>&</sup>lt;sup>3</sup>Department of Otorhinolaryngology-Head and Neck Surgery, Korea University Anam Hospital, Korea University College of Medicine, Seoul, Korea

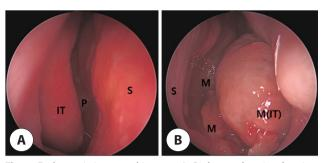

**Fig. 1.** Endoscopic intranasal images. A: Right nasal cavity showing nasal polyp. B: Left nasal cavity showing fragile tumorous mass filling nasal cavity with purulent discharge and easy touch bleeding. The mass is most predominant where inferior turbinate should originally be located. IT: inferior turbinate, M: mass, P: polyp, S: septum.

lobulated, hypervascular mass measuring 6.4×3.3×4.0 cm with heterogeneous enhancement and internal low-density areas within the left nasal cavity. This mass obliterated the left osteomeatal unit, resulting in left maxillary, ethmoidal, and frontal sinusitis. Bony remodeling with pressure erosion of nasal septum and left maxillary medial wall was noted (Fig. 2).

Excision of the left nasal cavity tumor, resection of the right nasal polyp, and bilateral functional endoscopic sinus surgery was performed. The tumor was lateralizing the left inferior turbinate, and upon removal, was suspected to origin from the left pterygopalatine fossa. Microscopic examination of the left nasal cavity tumor exhibited microcystic and tubular structures separated by fibrous septa. The tubular structures had abundant eosinophilic intraluminal material. Tumor cells displayed pale eosinophilic cytoplasm with granules and vacuoles. The nuclei exhibited round or

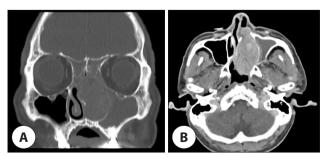

**Fig. 2.** Preoperative CT findings. A: Paranasal nonenhanced coronal CT image. B: Paranasal enhanced CT axial image. The images show hypervascular mass in left nasal cavity, with bony remodeling with pressure erosion of nasal septum and left maxillary medial wall. CT: computed tomography.

oval configurations with minimal atypia, characterized by fine and granular nuclear chromatin patterns. Immunohistochemical analyses demonstrated positivity for SOX10, S-100, GCDFP-15, CEA, and CK7, and negativity for p63, panTRK, GATA3, DOG1, and MUC4. Intraluminal secretory materials exhibited positivity for mucicarmine, Periodic acid–Schiff (PAS), and D-PAS staining (Fig. 3). CD 31 showed no lymphovascular invasion. Fluorescence *in situ* hybridization (FISH) employing the ZytoLight SPEC ETV6 Dual Color Break Apart Probe revealed ETV-6 gene rearrangement (Fig. 4), affirming the diagnosis of SC. The right nasal polyp was identified as a nasal polyp with a retention cyst.

Subsequent post-operative paranasal sinus magnetic resonance imaging (MRI) and positron emission tomography-CT (PET-CT) revealed a suspicious lesion suggestive of residual tumor within the left nasal cavity. No metastasis to distant organs was discerned, and the patient was staged cT-2N0M0. Following deliberation by the tumor board, surgical intervention followed by radiotherapy was planned. Two weeks following the initial surgery, left endoscopic modified medial maxillectomy was performed. Inferior turbinate, remnant middle turbinate, and medial wall of maxillary sinus were removed. The lesion suspected of harboring residual tumor on the left middle turbinate was removed en-bloc, and was confirmed as SC upon histology. Subsequently, the patient received 5400 cGy of radiotherapy. 2-year follow-up endoscopy, CT, PET-CT and MRI reported no evidence of residual tumor (Fig. 5).

## **Discussion**

SC typically manifest in the parotid gland (>70%), sub-mandibular gland (approximately 7%), and infrequently in the buccal mucosa, lip, soft and hard palate, minor salivary glands, base of tongue, and other sites.<sup>2)</sup> Presence of SC within the sinonasal cavity is extremely rare. SC presents as slow-growing, painless, well-circumscribed, non-encapsulated solitary mass with a characteristic white-gray hue. Lymphovascular invasion is uncommon. Histopathologically, SC can be cystic, tubular, solid, or papillary, and cytoplasm is

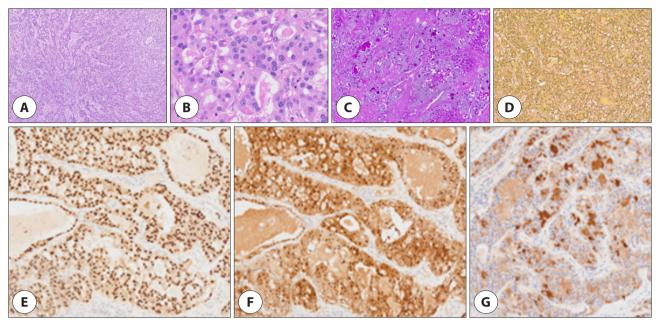

**Fig. 3.** Pathologic findings of the nasal cavity. A: Microcystic and tubular structure separated by fibrous septa (H&E,  $\times$ 50). B: Pale eosinophilic cytoplasm with vacuolation or granule (H&E,  $\times$ 400). C: Positive for PAS in secretions (PAS,  $\times$ 100). D: Positive for mucicarmine in secretory granules (mucicarmine,  $\times$ 100). E: Tumor cells show expression of SOX10 (SOX10,  $\times$ 100). F: Tumor cells diffusedly expressed S100 (S100,  $\times$ 100). G: Tumor cells show positivity for GCDFP-15 ( $\times$ 100). H&E: hematoxylin and eosin, PAS: periodic acid-schiff.

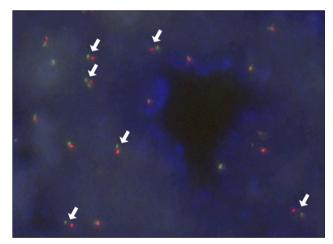

**Fig. 4.** Fluorescence in situ hybridization (FISH) demonstrating ETV6 rearrangement. Green fluorochrome direct labeled probe and orange fluorochrome directed labeled probe hybridizes proximal and distal to the ETV6 gene, respectively. Normal interphase cells are expected to show orange/green fusion signals. In tumor cells, green and orange signals are split (white arrows) (×800).

eosinophilic with multi-vacuolation. PAS staining typically reveals bubbly secretions within the tumor. Immunohistochemical analysis consistently demonstrates positivity for CK7, CK8, CK18, S-100 protein, vimentin, mammaglobin, GCDFP-15, SOX10, and GATA3, while being negative for DOG1, p40, and p63. Most SC cases harbor the recurrent balanced chromosomal translocation t(12;15) (p13;q25)

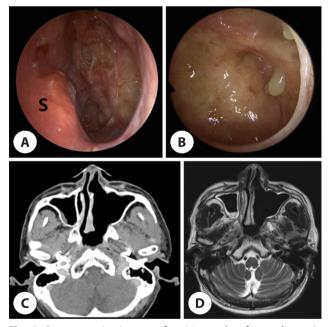

**Fig. 5.** Post-operative images after 24 months after endoscopic sinus surgery show no evidence of recurrence. A: Left nasal cavity seen under 0 degree endoscope. B: Left maxillary sinus seen from 70 degree angled endoscope. C: Paranasal enhanced CT axial image. D: Paranasal enhanced MRI axial T2 image. CT: computed tomography, MRI: magnetic resonance imaging, S: septum.

ETV6-NTRK3, but fusion of ETV6 with other genes are found on rare occasions.<sup>3-6)</sup>

Differentiating SC from other carcinoma types can pose

a diagnostic challenge. Primary adenocarcinomas of the sinonasal tract are categorized into non-salivary and salivary types. Non-salivary types encompass intestinal-type adenocarcinoma (ITAC) and non-intestinal-type adenocarcinoma (non-ITAC). Non-ITACs encompass a heterogeneous group exhibiting morphologic and cytologic diversity, rendering SC susceptible to initial misclassification as non-ITAC due to shared histopathologic characteristics, including structural, cytomorphic, and immunoreactive features such as strong CK7 and S100 immunoreactivity. Features that distinguish the two include immunohistochemistry for mammaglobin, GCDFP-15 and ETV6 FISH.<sup>3)</sup> Notably, non-ITACs featuring ETV-NTRK3 fusion events have also been documented, however in those cases, non-ITACs were predominantly tubular, were arranged in back-to back pattern with scarce intervening stroma and secretory features, and showed positivity for DOG-1 and negativity or patchy positivity for S100, making the diagnosis between non-ITAC and SC challenging yet possible.<sup>7)</sup>

Overall, the prognosis of SC appears favorable. Boon et al. conducted a study involving 31 patients diagnosed with SC, reporting 5- and 10-year overall survival rates of 95% and 5- and 10-year disease-free survival rates of 89%. None of the 31 patients exhibited distant metastasis, with only one patient experiencing local recurrence. This suggests that, due to the low-grade nature of SC, prognosis is generally promising. However, cases of high-grade transformation in salivary gland carcinoma including SC are being reported,

showing poor clinical outcome.<sup>3)</sup> Our case did not show high-grade features such as solid pattern, necrosis, or high nuclear polymorphism on histology. Meanwhile, NTRK-ETV6 fusion gene is being studied as an actionable target for curing the disease, with TRK inhibitors showing high response rates,<sup>9)</sup> making the correct diagnosis for SC clinically important as novel therapy may be applied.

To our knowledge, there have been 10 documented cases of SC within the sinonasal cavity (Table 1),<sup>3,10–15)</sup> with none reported in Korea. Aside from one case not elaborated upon in the original report and one pediatric case characterized by high-grade morphology, all cases underwent surgical resection, and six cases additionally received radiotherapy. All eight cases that underwent follow-up assessments exhibited no evidence of disease. Follow-up period ranged from 8 months to 164 months.

This case report has certain limitations. First, mammaglobin staining was not performed. WHO 5th edition criteria necessitate positivity for SOX 10, S100, and mammaglobin for the diagnosis of SC. In light of the unavailability of mammaglobin staining at our institution, GCDFP-15 staining, a useful marker in the diagnosis of breast carcinoma alongside mammaglobin, was performed and demonstrated positivity. In addition, SC typically exhibits positivity for panTRK and GATA3, both of which were negative in our case. As such, we conducted a FISH test to provide supplementary evidence of SC, which confirmed the presence of ETV6 gene translocation. Second, the follow-up duration in

Table 1. Previous reports of sinonasal secretory carcinoma

Case	Age (year) and sex	Location	Size (cm)	Treatment	Outcome and follow-up (months)
Lurquin et al. <sup>10)</sup>	67 / F	Left ethmoid sinus	NA	NA	NA
Xu et al. <sup>3)</sup>	61 / M	Left maxillary sinus	4.2	Surgery+RT	NED/8
Baneckova et al. 12)	51 / F	Right nasal septum	1.5×1.5×0.4	Surgery	NED / 168
Baneckova et al. 12)	65 / F	Right nasal cavity	4×4×1.5	Surgery+RT	NED / 48
Wu et al. <sup>13)</sup>	72 / M	Left inferior turbinate	0.8×0.4	Surgery	NA
Willis et al. <sup>11)</sup>	39 / M	Left maxillary sinus	NA	Surgery+RT	NED / 12
Yue et al. <sup>14)</sup>	63 / M	Right maxillary sinus	5.3×3.5×1.7	Surgery+RT	NED / 79
Yue et al. <sup>14)</sup>	78 / F	Left nasal septum	4.2×2.1×1	Surgery	NED / 164
Yue et al. <sup>14)</sup>	49 / M	Right nasal cavity	2.8×2.1×1.5	Surgery+RT	NED / 118
Cardoni et al. 15)	12 / F	Right maxillary sinus	6.2×4.8	Chemotherapy+surgery+RT	NED / 16

NA: not available, NED: no evidence of disease, RT: radiotherapy.

our case report was relatively short compared to certain previous sinonasal SC case reports. The patient is scheduled for biannual follow-up assessments, and further evaluation and management may be needed if tumor recurrence is suspected.

In summary, we have documented a case involving a 62-year-old male patient presenting with SC within the sinonasal cavity. The patient underwent surgery followed by radiotherapy, displaying no signs of recurrence after 24 months. While SC may be initially confused with non-ITAC, precise diagnosis is imperative due to its prognostic and therapeutic ramifications. Continued follow-up studies and future research endeavors on SC will contribute to a deeper understanding of this rare disease and the development of optimal treatment strategies.

### Acknowledgements

Not applicable.

### **Funding Information**

Not applicable.

#### Conflicts of Interest

No potential conflict of interest relevant to this article was reported.

#### **ORCID**

Dongha Kim, https://orcid.org/0000-0002-5614-9395 Wookjin Oh, https://orcid.org/0000-0002-8802-4298 Aeree Kim, https://orcid.org/0000-0001-9645-2156 Jae-Min Shin, https://orcid.org/0000-0002-2090-9612

#### **Author Contribution**

Conceptualization: Shin JM.

Data curation: Kim A, Shin JM.

Formal analysis: Kim D, Oh W.

Methodology: Kim A, Shin JM.

Investigation: Kim D, Oh W, Shin JM. Writing - original draft: Kim D, Oh W.

Writing - review & editing: Kim D, Oh W, Kim A, Shin JM.

#### **Ethics Approval**

Not applicable.

#### References

- Skálová A, Vanecek T, Sima R, Laco J, Weinreb I, Perez-Ordonez B, et al. Mammary analogue secretory carcinoma of salivary glands, containing the ETV6-NTRK3 fusion gene: a hitherto undescribed salivary gland tumor entity. Am J Surg Pathol 2010;34(5):599-608.
- Alves LDB, de Melo AC, Farinha TA, de Lima Araujo LH, Thiago LS, Dias FL, et al. A systematic review of secretory carcinoma of the salivary gland: where are we? Oral Surg Oral Med Oral Pathol Oral Radiol 2021;132(4):E143-52.
- Xu B, Aryeequaye R, Wang L, Katabi N. Sinonasal secretory carcinoma of salivary gland with high grade transformation: a case report of this under-recognized diagnostic entity with prognostic and therapeutic implications. Head Neck Pathol 2018;12(2):274-8.
- Skalova A, Michal M, Simpson RHW. Newly described salivary gland tumors. Mod Pathol 2017; 30(s1):S27-43.
- Seethala RR, Stenman G. Update from the 4th edition of the World Health Organization classification of head and neck tumours: tumors of the salivary gland. Head Neck Pathol 2017;11(1):55-67.
- Skálová A, Hyrcza MD, Leivo I. Update from the 5th edition of the World Health Organization classification of head and neck tumors: salivary glands. Head Neck Pathol 2022;16(1):40-53.
- Andreasen S, Skálová A, Agaimy A, Bishop JA, Laco J, Leivo I, et al. ETV6 gene rearrangements characterize a morphologically distinct subset of sinonasal lowgrade non-intestinal-type adenocarcinoma: a novel translocation-associated carcinoma restricted to the sinonasal tract. Am J Surg Pathol 2017;41(11):1552-60.
- 8. Boon E, Valstar MH, van der Graaf WTA, Bloemena E, Willems SM, Meeuwis CA, et al. Clinicopathological

- characteristics and outcome of 31 patients with ETV6-NTRK3 fusion gene confirmed (mammary analogue) secretory carcinoma of salivary glands. Oral Oncol 2018;82:29-33.
- Cocco E, Scaltriti M, Drilon A. NTRK fusion-positive cancers and TRK inhibitor therapy. Nat Rev Clin Oncol 2018;15(12):731-47.
- Lurquin E, Jorissen M, Debiec-Rychter M, Hermans R, Hauben E. Mammary analogue secretory carcinoma of the sinus ethmoidalis. Histopathology 2015;67(5):749-51.
- Willis K, Bullock M, Rigby MH. A case report of surgical resection of secretory carcinoma in the maxillary and ethmoid sinus. Int J Surg Case Rep 2021;81: 105750.
- 12. Baneckova M, Agaimy A, Andreasen S, Vanecek T, Steiner P, Slouka D, et al. Mammary analog secretory carcinoma of the nasal cavity: characterization of 2 cases and their distinction from other low-grade sinonasal

- adenocarcinomas. Am J Surg Pathol 2018;42(6):735-43.
- 13. Wu B, Loh TKS, Vanecek T, Michal M, Petersson F. (Mammary analogue) secretory carcinoma of the nasal cavity: report of a rare case with p63 and DOG1 expression and uncommon exon 4-exon 14 ETV6-NTRK3 fusion diagnosed with next generation sequencing. Head Neck Pathol 2020;14(2):542-9.
- 14. Yue C, Zhao X, Ma D, Piao Y. Secretory carcinoma of the sinonasal cavity and pharynx: a retrospective analysis of four cases and literature review. Ann Diagn Pathol 2022;61:152052.
- 15. Cardoni A, De Vito R, Milano GM, De Pasquale MD, Alaggio R. A pediatric case of high-grade secretory carcinoma of the maxillary sinus with ETV6::NTRK3 gene fusion, therapeutic implications, and review of the literature. Pediatr Dev Pathol 2023;26(1):59-64.