

가 가
 : 8.6 g/dl,
 27.6%, 26 µg/dl, 476 µg/dl,
 dl,
 :
 가 (Fig. 1).
 :
 가



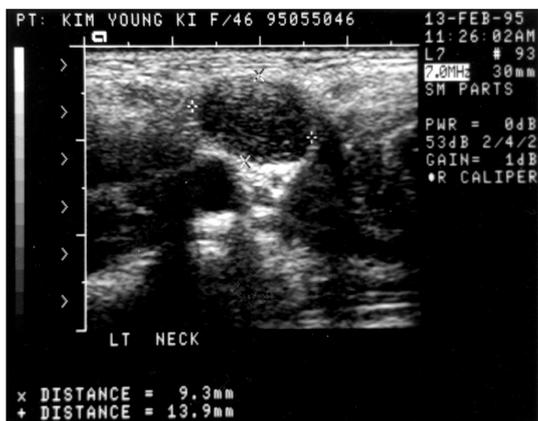

Fig. 1. The Neck Ultrasonography : 2.4 x 1.1 cm sized ovoid hypoechoic hypervascularized mass was seen in left submandibular region.



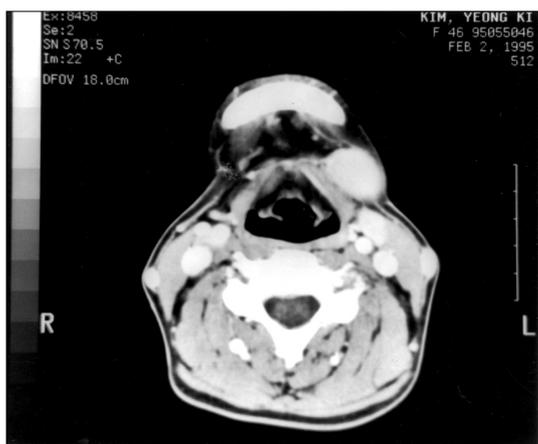

Fig. 2. Contrast enhanced CT shows well defined homogeneous enhanced mass at the left submandibular space.

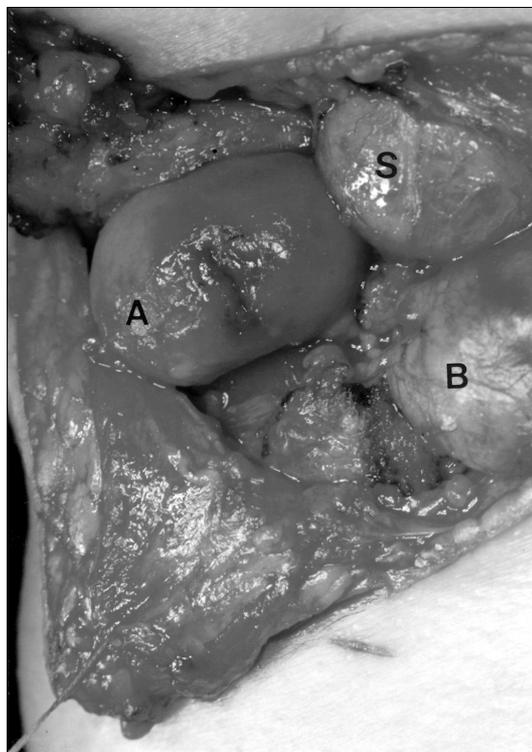

Fig. 3. Operative finding shows well capsulated masses at left submandibular and left subdiaphragmatic area. The masses were easily removed from adjacent vascular structure. A,B : The masses, S : Submandibular gland.

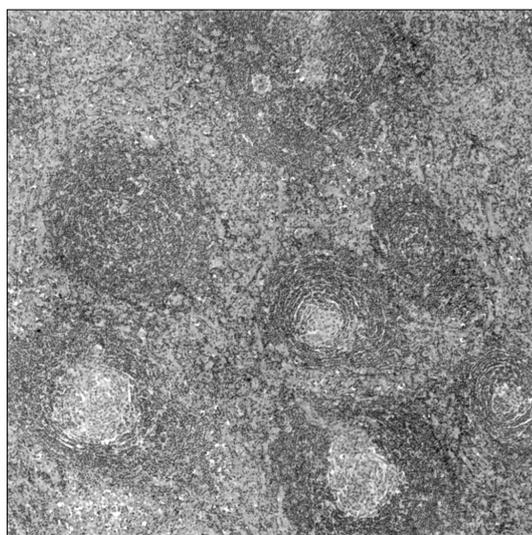

Fig. 4. Microscopic finding shows lymphoid follicles in large number with small, involuted and partly collagenized germinal centers (H & E, x 40).

