

## 후두경피증 환자의 수술적 치료 2예

중앙대학교 의과대학 이비인후과교실  
김경수 · 서강욱 · 백상흠 · 양훈식

## Two Cases of Surgical Management of Pachyderma Laryngis

Kyung-Soo Kim, MD, Gang-Wook Seo, MD, Sang-Hum Bak, MD and Hoon-Shik Yang, MD

*Department of Otorhinolaryngology-Head and Neck Surgery, Chung-Ang University,  
College of Medicine, Seoul, Korea*

–ABSTRACT–

Laryngopharyngeal reflux (LPR) is somewhat different from classic gastroesophageal reflux disease in its patterns, mechanism, manifestations and so on. The chief complaints of LPR are known as sore throat, throat clearing, hoarseness and foreign body sensation, but heartburn is uncommon. Laryngeal manifestations of LPR are reported as globus pharyngeus, reflux laryngitis, pachyderma laryngis, contact granuloma or ulcer, laryngeal leukoplakia, Reinke's edema, posterior glottic stenosis, subglottic stenosis, laryngomalacia, vocal nodule or cyst, paroxysmal laryngospasm, malignancy, etc. Treatment for LPR includes changes of the diet pattern and lifestyle, and acid-suppressing therapy (Medication and Antireflux surgery). Authors report two cases of effective management of pachyderma laryngis with huge interarytenoid mass associated with LPR which was refractory to medical treatment. Surgical excision of the lesion was effective for resolving symptoms and shortened treatment period. (*J Clinical Otolaryngol* 2004;15:294-298)

**KEY WORDS :** Laryngopharyngeal reflux · Pachyderma laryngis · Laryngoscopic surgery.

## 서론

서론

가

가

가

( , , ) (

)

(LPR, laryngopharyngeal reflux)

가

가

: 2004 9 24  
: 2004 11 23  
: , 100 - 272 2가 82 - 1  
: (02) 2260 - 2175, 2176 . : (02) 2264 - 2174  
E - mail : cauent@hananet.net

"Elephant skin"                   가

                                       가                   가



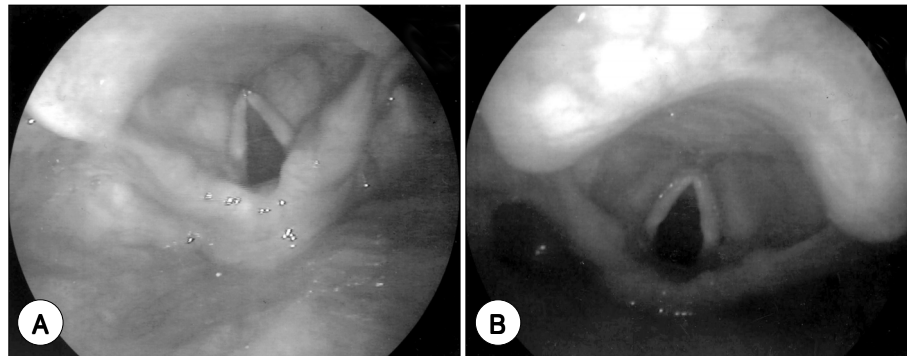

**Fig. 3.** Postoperative laryngoscopic view (4 weeks). A : Interarytenoid fold is mild edematous, but much improved in Case 1. B : Interarytenoid fold is nearly normalized in Case 2.

증례 2 :

49 5 가<sup>2)</sup>  
 4~5 , Noordzij<sup>3)</sup>  
 , 2 가 (Throat clearing)  
 가 (Fig. 1), H<sub>2</sub>-blocker Cisapride  
 8 ,<sup>3)</sup>  
 Jet - Ventilation 가  
 1 가<sup>4)</sup> 24 pH  
 (ambulatory 24 - hr double probe pH monitoring)  
 가 가<sup>5)</sup>  
 (Fig. 2). 24 pH  
 2 가  
 ( 1 )  
 (Fig. 3).

## 고찰

1) Pseudosulcus vocalis  
 2) (Ventricular obliteration)  
 3) / (Erythema/hyperemia)  
 4) (Vocal cord edema)  
 5) (Diffuse laryngeal edema)  
 Peter<sup>6)</sup>  
 8가

- 6) (Posterior commissure hypertrophy) , Jaroma<sup>12)</sup>
- 7) (Granuloma/Granulation) , .
- 8) (Thick endolaryngeal mucus)

Endolaryngeal airway/whole larynx

Grade 1~4

Grade 3, “Elephant Skin” 가 가, Throat  
clearance 가,

가

가

8

Close 5)

가

가

가

Bough 7)

가

가

(H<sub>2</sub> - blocker)

## Cisapride

Proton pump

**중심 단어 :**

inhibitor(PPI)      cisapride

## REFERENCES

- 1) Koufman JA. *The otolaryngologic manifestations of gastroesophageal reflux disease. A clinical investigation of 225 patients using ambulatory 24-hour pH monitoring and an experimental investigation of the role of acid and pepsin in the development of laryngeal injury. Laryngoscope 1991;101:1-65.*
- 2) Koufman JA. *Laryngopharyngeal reflux is different from classic gastroesophageal reflux disease. Ear Nose Throat J 2002;81:7-9.*
- 3) Noordzij JP, Khidr A, Desper E, Meek RB, Reibel JF, Levine PA. *Correlation of pH probe-measured laryngopharyngeal reflux with symptoms and signs of reflux laryngitis. Laryng-*

- scope 2002;112:2192-5.
- 4) Koufman J, Sataloff RT, Toohill R. *Laryngopharyngeal reflux: Consensus Report. J Voice* 1996;10:215-6.
- 5) Close LG. *Laryngopharyngeal manifestations of reflux: diagnosis and therapy. Eur J Gastroenterol Hepatol* 2002;14:S23-27.
- 6) Peter C, Belafsky PC, Postma GN, Amin MR, Koufman JA. *Symptoms and findings of laryngopharyngeal reflux. Ear Nose Throat J* 2002;81:10-3.
- 7) Bough ID Jr, Sataloff RT, Castell DO. *Gastroesophageal reflux laryngitis resistant to omeprazole therapy. J Voice* 1995;9:205-11.
- 8) Koufmann JA. *Gastroesophageal reflux and voice disorders. In: Rubin, editor. Diagnosis and treatment of voice disorders. 1st ed. New York, Tokyo: Igaku-Shoin; 1995. p.161-75.*
- 9) Hanson DG, Kamel PL, Kahrilas PJ. *Outcomes of anti-reflux therapy for the treatment of chronic laryngitis. Ann Otol Rhinol Laryngol* 1995;104:550-5.
- 10) Metz DC, Childs ML, Ruiz C, Weinstein GS. *Pilot study of the oral omeprazole test for reflux laryngitis. Otolaryngol Head & Neck Surg* 1997;116:41-6.
- 11) Rival R, Wong R, Mendelsohn M. *Role of gastroesophageal reflux disease in patients with cervical symptoms. Otolaryngol Head & Neck Surg* 1995;113:364-9.
- 12) Jaroma M, Pakarinen L, Nuutinen J. *Treatment of vocal cord granuloma. Acta Otolaryngol* 1989;107:296-9.