

수두백신 접종한 4세 정상 소아에서 발생한 Ramsay-Hunt 증후군 1예

경상대학교 의과대학 경상대학교병원 이비인후과학교실
안성기 · 송민성 · 전시영 · 박정제

A Case of Ramsay-Hunt Syndrome in a 4-Year-Old Normal Child after Varicella Vaccination

Seong Ki Ahn, MD, Min Sung Song, MD, Sea Yuong Jeon, MD and Jung Je Park, MD

Department of Otolaryngology, College of Medicine, GyeongSang National University, Jinju, Korea

—ABSTRACT—

Ramsay-Hunt syndrome (Herpes zoster oticus) is characterized by a herpes zoster eruption of the head and neck complicated by facial palsy. The syndrome is caused by reactivation of latent varicella-zoster virus in the geniculate ganglion. This disorder affects mostly adult, but small cases of children with herpes zoster oticus have been reported. Therefore it is considered rare in children, especially those under the age of 6. We report Ramsay-Hunt syndrome in a 4-year-old normal child after varicella vaccination with a review of literatures. (J Clinical Otolaryngol 2004;15:290-293)

KEY WORDS : Herpes zoster oticus · Child.

서 론

Ramsay - Hunt (Herpes zoster oticus) 가 .
zoster oticus) ,
, , , 1985 Kim ⁸⁾ Ramsay - Hunt 25
, 9 1 , 1995
Varicella - zoster Shin ⁹⁾ 18 9
. 1907 Hunt¹⁾ Ramsay - Hunt 1 .
, 6 Ramsay - Hunt 4
: 2004 9 24
: 2004 11 23
: , 660 - 702 90

증 례

: (055) 750 - 8178 · : (055) 759 - 0613
E - mail : skahn@gsnp.gsnu.ac.kr

4

4

Fig. 1. A : Multiple vesicular eruptions are seen on the right auricle. B : A photograph shows the right facial nerve paralysis corresponding to H-B grade III.

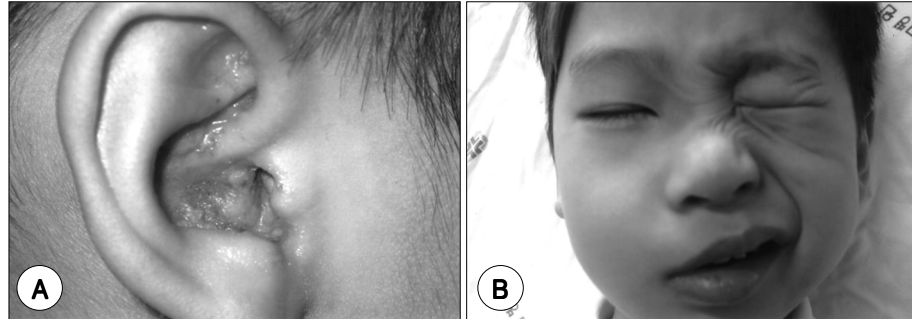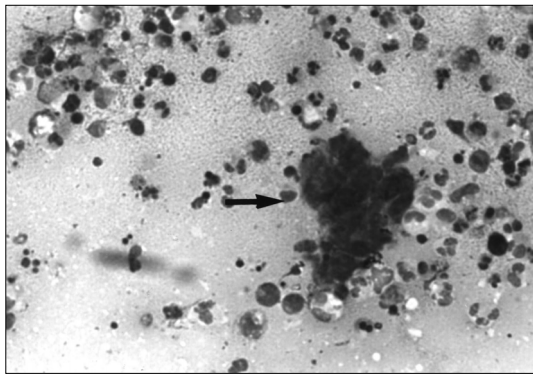

Fig. 2. Light microscopic finding shows multineucleated giant cell (arrow) (toluidine-blue stain, $\times 400$).

nucleated giant cell) (Fig. 2), ELISA(Enzyme Linked Immunosorbent Assay)

Varicella - zoster IgG
IgM

acyclovir

Acyclovir Kg 10 mg 8 7

, prednisolone Kg 1 mg 10 5

4

14 (electroneuronography)

86%

4

가
(varicella vaccination)

고 찰

2~3 mm (Fig. 1A),

Ramsay - Hunt

6 가

House - Brackmann (1985) Grade

6

(Fig. 1B).

5)6)

1986

(topognostic test)

(Schirmer's test)

6

가 가

1988

가 가

가

Ramsay - Hunt

6)

Tzanck

(multi-

가⁵⁾⁶⁾

가 . , ,

가 가 Tzanck

⁵⁾ Heathfield ¹⁰⁾ 가

Devriese¹¹⁾ 3 1 가

Yalaburgi ¹²⁾ 2 ¹⁵⁾

(meningococcal meningitis) Tzanck

Ramsay - Hunt , Varicella - zoster

가 가 IgG IgM

가 . , zovirax® (acyclovir)

3 ⁵⁾⁹⁾¹⁶⁾ Zovirax®

(herpes virus poly-

merase) DNA

¹³⁾ Hato ⁶⁾ 가

가 Ramsay - Hunt

가 . postherpetic neuralgia

¹³⁾¹⁴⁾ Ramsay - Hunt 가

acyclovir ¹¹⁾¹⁵⁾

가 Ramsay - Hunt

Bell 가

Varicella - zoster ,

가 ,

가 ⁶⁾¹⁵⁾

(spe- 4

cific immunity) 4

Ramsay - Hunt Ramsay - Hunt 1

가

중심 단어 :

REFERENCES

- 1) Hunt JR. *On herpetic inflammation of the geniculate ganglion-a new syndrome and its complication. J Nev Ment Dis* 1907;34:73-96.
- 2) O'Neil H. *Herpes zoster auris ("geniculate" ganglionitis). Arch Otolaryngol* 1945;42:309-26.
- 3) Crabtree JA. *Herpes zoster oticus. Laryngoscope* 1968;78:1853-78.
- 4) Yalaburgi SB, Mistry PK. *Bell's palsy-varicella zoster virus and meningitis. J laryngol Otol* 1977;91:1073-5.
- 5) Bjerkhoel A, Hyden D. *Ramsay-Hunt syndrome in a pre-school infant. ORL* 1989;51:251-4.
- 6) Hato N, Kisaki H, Honda N, Gyo K, Murakami S, Yanagihara N. *Ramsay-Hunt syndrome in children. Ann Neurol* 2000;48:254-6.
- 7) Baba K, Yabuuchi H, Takahashi M, Ogra PL. *Increased incidence of herpes zoster in normal children infected with varicellar zoster during infancy. J Pediatr* 1986;108:372-7.
- 8) Kim KI, Cho CK, Cha CI, Ahn HY. *A clinical study of Ramsay-Hunt syndrome. Korean J Otolaryngol* 1985;28:27-34.
- 9) Shin KW, Yang IA, Cho KS, Im SK, Lee SH. *Clinical study of the prognosis of Ramsay-Hunt syndrome. Korean J Otolaryngol* 1995;38:57-63.
- 10) Heathfield KWG, Mee AS. *Prognosis of the Ramsay Hunt syndrome. Br Med J* 1978;1:343-4.
- 11) Devriese PP. *Facial paralysis in cephalic herpes zoster. Ann Otol Rhinol laryngol* 1968;77:1101-19.
- 12) Yalaburgi SB, Mistry PK. *Bell's palsy-varicella zoster and meningitis. J Laryngol Otol* 1877;91:1073-5.
- 13) Kim SJ, Lee YS, Seo SR, Chun DK, Lee JR, Lee SC. *Two cases of herpes zoster in healthy children after varicella vaccination. Korean J Dermatol* 2001;39:250-2.
- 14) Matsubara K, Nigami H, Harigaya H, Baba K. *Herpes zoster in a normal child after varicella vaccination. Acta Paediatr Jpn* 1995;37:648-50.
- 15) Dickins JRE, Smith JT, Graham SS, Rock L. *Herpes zoster oticus: Treatment with intravenous acyclovir. Laryngoscope* 1988;98:776-9.
- 16) Kimitsukki T, Komtyama S. *Ramsay-Hunt syndrome in a 4-year-old child. Eur Arch Otorhinolaryngol* 1999;256 Suppl 1:S6-7.