

## 내시경과 Nd-YAG Laser를 사용한 선천성 후비공폐쇄의 치료

곽기용 · 송영창 · 장철호

## Transnasal Endoscopic Approach using Nd : YAG Laser for Choanal Atresia

Keeyong Kwak, MD, Youngchang Song, MD and Chulho Jang, MD

Department of Otolaryngology, Wonkwang Medical School, Iksan, Korea

## - ABSTRACT -

Choanal atresia is a congenital anomaly usually diagnosed at birth. The transnasal endoscopic route offers excellent visualization of the posterior choana, so the ability to open the defect widely with a high surgical success rate. Recently we have treated a case of unilateral membranous type using Nd : YAG laser. The advantage of the Nd : YAG laser is its fiber-optic delivery, allowing the laser to be hand-held, giving greater precision. Laser ablation of the obstructing tissues was attempted through a videoendoscope. The procedure was found to be safe, quick, with minimal morbidity and a shorter in-patient stay. Good nasal airway was achieved. We present the result of the transnasal endoscopic approach using Nd : YAG laser with review of literature. (**J Clinical Otolaryngol 1999;10:87-89**)

**KEY WORDS** : Choanal atresia · Transnasal endoscopic approach · Nd : YAG laser.

서 론

Nd : YAG

3

가

Shigeru <sup>1)</sup>

증 례

: 3

: ,

가 :

:

Lee <sup>2)</sup>

KTP/532

: 1998 11 4

: 1998 2 7

: , 570 - 711

344 - 2

:

가

(Fig. 1).

: (0653) 850 - 1311 · : (0653) 841 - 6556

E - mail : chul@wonms.uonkwang.ac.kr

(Fig. 2).

: , ,  
:  
:  
:  
0° : 4 mm  
du -  
ckbill elevator 가  
cup forceps 2.7 mm

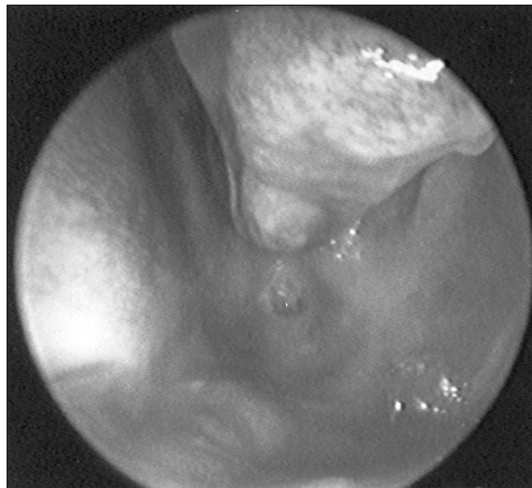

**Fig. 1.** The picture shows the preoperative endoscopic view of complete choanal atresia.

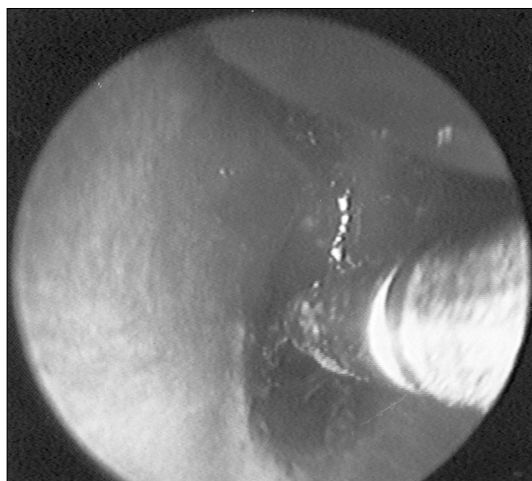

**Fig. 3.** The picture shows the intraoperative ablation using the Nd : YAG laser under endoscope.

30°  
4 mm 0° 0.2 mm  
tip Nd : YAG  
(Fig. 3).  
silicon tube 3  
3  
2 1  
2  
(Fig. 4).

고 찰

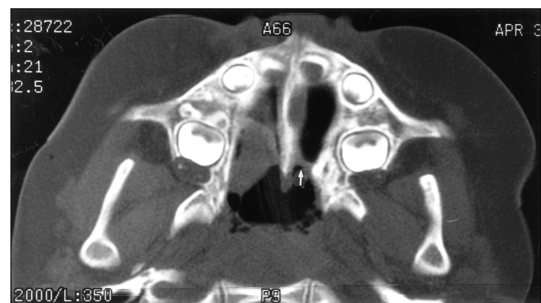

**Fig. 2.** The axial CT film shows the atresia at the left side. Arrow indicates the soft tissue density which forms the atresia.

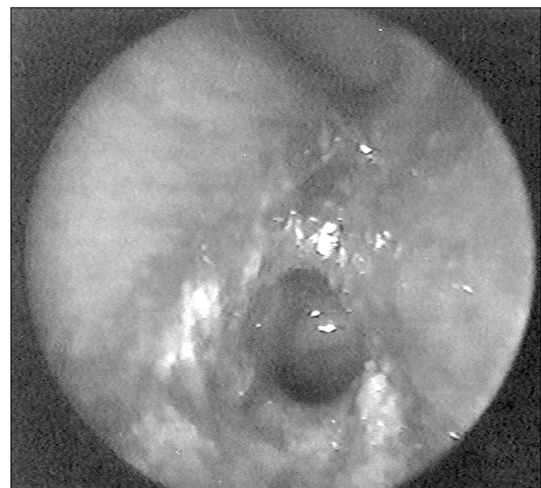

**Fig. 4.** Postoperative endoscopic finding shows the well patent choana.

: Nd : YAG laser

가 90%

가

3-8)

가

요 약

3

Nd : YAG

가 . Healy <sup>9)</sup>

CO<sub>2</sub>

1998

poster

## REFERENCES

- 1) Shigeru F, Kazunori I, Tetsuya S, Masaru O. *Laser beam in treating congenital choanal atresia in three patients. Acta Otolaryngol Suppl 1994;517:33-5.*
- 2) Lee YB, Kang HG, Jin SM, Park JH. *Management of congenital choanal atresia with the KTP/532 laser. Korean J Otolaryngol 1997;40:759-62.*
- 3) Chon KM, Joe BW, Kim HC, Kim CS, Yun BY. *Two cases of congenital choanal atresia. Korean J Otolaryngol 1989;32:954-9.*
- 4) Lee SH, Eun SJ, Park MH, Suh JS. *Two cases of congenital choanal atresia. Korean J Otolaryngol 1990;33:637-42.*
- 5) Bae KS, Jung EJ, Shon YK, Han SW, Synn KS. *A case of bilateral choanal atresia in the neonate. Korean J Otolaryngol 1983;26:699-702.*
- 6) Shim KS, Kim SD, Yoon KM, Park SI. *Two cases of choanal atresia. Korean J Otolaryngol 1984;27:159-62.*
- 7) Choi SM, Kim NY, Kim HK, Kim HS. *A case of choanal atresia. Korean J Otolaryngol 1994;37:1320-4.*
- 8) Kim H, Chung JS, Yoo YW, Seo JY, Yoon HM. *Endoscopic transnasal approach of choanal atresia. Korean J Otolaryngol 1996;39:1040-3.*
- 9) Trevor McGill, Geza J. Jako, M. Stuart Strong, Charles W. Vaughan. *Management of choanal atresia with the carbon dioxide laser. Ann Otol-Laryngol 1978;87:658-62.*
- 10) Furuta S, Itoh K, Shima T, Ohyama M. *Laser beam in treating congenital choanal atresia in three patients. Acta Otolaryngol Suppl (Stockh) 1994;517:33-5.*
- 11) Freng A. *Surgical treatment of congenital choanal atresia. Ann Otol Rhinol Laryngol 1983;88:251-5.*
- 12) Reda K. *Transnasal endoscopic approach in congenital choanal atresia. Laryngoscope 1994;104:642-6.*
- 13) Caldarelli DD, Friedberg SA. *Transnasal microsurgical correction of choanal atresia. Laryngoscope 1977;87:2023-30.*
- 14) Grundfast KM, Thomsen JR, Barber CS. *An improved stent method for choanal atresia repair. Laryngoscope 1990;00:1132-3.*
- 15) Stankiewicz JA. *The endoscopic repair of choanal atresia. Otolaryngol Head Neck Surg 1990;103:931-7.*